# QRS Fragmentation is Associated with Functional Mitral Regurgitation and Papillary Muscle Dyssynchrony in Patients with Non-ischemic Dilated Cardiomyopathy and Sinus Rhythm

Kursat Tigen MD<sup>1</sup>, Tansu Karaahmet MD<sup>1</sup>, Emre Gurel MD<sup>1</sup>, Selcuk Pala MD<sup>1</sup>, Cihan Dundar MD<sup>1</sup>, Mustafa Akcakoyun MD<sup>1</sup>, Cihan Cevik MD<sup>2</sup>, Ozcan Basaran MD<sup>1</sup>, Yelda Basaran MD<sup>1</sup>

<sup>1</sup>Kartal Kosuyolu Heart Education and Research Hospital, Cardiology Division, Istanbul, Turkey <sup>1</sup>Texas Tech University Health Sciences Center, Department of Internal Medicine, Lubbock, TX

#### ABSTRACT

Aim: We investigated the impact of fragmented QRS (fQRS) complexes on ECG in predicting papillary muscle dyssynchrony and functional mitral regurgitation in patients with non-ischemic dilated cardiomyopathy with narrow QRS and sinus rhythm.

**Methods:** Thirty-one non-ischemic dilated cardiomyopathy patients with fQRS and 16 patients without fQRS were evaluated for intraventricular and papillary muscle dyssynchrony. All patients were in sinus rhythm and having narrow QRS intervals. Maximal Ts (duration between the beginning of the QRS complex and myocardial peak systolic velocity), difference between basal septal and lateral myocardial segments (ASE Sep-Lat Sys) and anterolateral and posteromedial papillary muscles (ASE Inter PAP Sys) were calculated to assess synchronicity. **Results:** The patients with fQRS had significantly higher mitral regurgitant volume (p=0.043), shorter E wave deceleration (p=0.01) and isovolumetric relaxation time (p=0.044), lower basal septal (p=0.033) and lower basal lateral (p=0.033) values than patients without fQRS complexes.

**Conclusion:** fQRS was associated with intraventricular and papillary muscle dysssynchrony and more severe functional mitral regurgitation in patients with non-ischemic dilated cardiomyopathy and sinus rhythm. The presence of fQRS complexes may be useful in selecting patients for cardiac resynchronization therapy.

Key Words: Mitral stenosis, mitral balloon valvuloplasty, left ventricular function, tissue Doppler Imaging

## ÖZET

## Sinüs Ritmindeki Non-iskemik Dilate Kardiyomiyopatili Hastalarda EKG'de Fragmante QRS Varlığı Papiller Kas Dissenkronisi ve Fonksiyonel Mitral Yetersizliği ile İlişkilidir

Amaç: Çalışmamızda dar qrs'li non-iskemik dilate kardiyomiyopatili hastalarda ekg'de fragmante qrs varlığının fonksiyonel mitral yetersizliği ve papiller kas asenkroni ile ilişkisi incelendi.

**Metodoloji:** Sol ventrikül ejeksiyon fraksiyonu < %40 olan sinüs ritmindeki dar (<120msn) fragmante qrs'li 31 hasta ve bazal ekg'sinde fragmantasyon olmayan 16 dar qrs'li non-iskemik dilate kardiyomiyopatili hasta prospektif olarak çalışmaya dahil edildi. Senkronisite incelemesi için sol ventrikül bazal septal ve lateral segmentlerinin Ts (qrs kompleksinin başlangıcı referans noktası olarak alınarak miyokardiyal pik sistolik velositeye kadar geçen süre) değerleri arasındaki maksimal fark (ASE Sep-Lat Sys) ve anterolateral ve posteromedial papiller kasların Ts değerleri arasındaki maksimal fark (ASE Inter PAP Sys) hesaplandı. Fonksiyonel mitral yetersizliğinin derecesi PISA metodu ile değerlendirildi.

**Bulgular:** İstirahat ekg'sinde fargmantasyon olan hastaların mitral kaçak hacimleri anlamlı olarak yüksek (p=0.043), E dalga deselerasyon zamaları (p=0.01) ve izovolumetrik relaksasyon zamanları (p=0.044) anlamlı olarak kısa, bazal septum (p=0.033) ve bazal lateral (p=0.07) TDI pik sistolik velositeleri anlamlı olarak düşük, ASE Sep-Lat Sys (p=0.041) ve ASE Inter PAP Sys (p=0.033) anlamlı şekilde yüksek bulundu.

**Sonuç:** Sinüs ritmindeki dar qrs'li non-iskemik dilate kardiyomiyopatili hastalarda bazal ekg'de fragmantasyon varlığı, intraventriküler ve papiller kas asenkronisi ve yüksek fonksiyonel mitral yetersizliği kaçak volümü ile ilişkilidir. Ekg'de fragmantasyon varlığı kardiyak resenkronizasyon tedavisinden fayda görebilecek, intraventriküler ve papiller kas asenkronisi yönünden araştırılması gereken dar qrs'li non-iskemik dilate kardiyomiyopatili hastaların belirlenmesinde önemli bir parametredir.

Anahtar Kelimeler: Kardiyomiyopati, dissenkroni, fragmante QRS

#### INTRODUCTION

Heart failure is an important health problem that affects many people.(1-3) Functional mitral regurgitation (FMR) indicates increased mortality in patients with dilated cardiomyopathy (DCM). (4,5) Functional mitral regurgitation is secondary to decreased transmitral pressure gardient, left ventricular dilatation and spherization, altered mitral annulus, papillary muscle, and mitral valve geometry, dyssynchronic left ventricular and papillary muscle contractions in patients with DCM. (6-12) Cardiac resynchronization therapy (CRT) improves functional capacity, functional mitral regurgitation, morbidity, and mortality in patients with heart failure. (9-11, 13-16) Improved coordination of papillary muscular contractions may be the reason of decreased functional mitral regurgitatant volume following CRT. Intraventricular dyssynchrony has been reported in patients with narrow QRS intervals as well. (17-21) However, the prevalence of dyssynchrony in patients with narrow QRS intervals is lower than patients with wide QRS complexes, hence CRT indications for patients with narrow QRS are limited. (17,18,20) The presence of fragmented QRS complexes (fQRS) in patients with coronary artery disease has been associated with regional myocardial damage, increased cardiac adverse events, and decreased event-free survival. (22-24) fQRS complexes are also seen in patients with left ventricular aneurysms. (25,26) We investigated the impact of fragmented QRS complexes on ECG in predicting papillary muscle dyssynchrony and functional mitral regurgitation in patients with non-ischemic dilated cardiomyopathy with narrow QRS and sinus rhythm.

#### **METHODS**

The present study was conducted at the heart failure clinic at the Kosuyolu Heart Education and Research Hospital. Forty-seven non-ischemic DCM patients with an LV ejection fraction less than 40% and sinus rhythm having narrow (less than 120 ms) are consecutively recruited. Thirty-one patients in this cohort were detected to have fQRS complexes and 16 patients did not have fQRS in their 12 lead ECGs. All patients had heart failure symptoms and were receiving beta-blockers, angiotensin converting enzyme inhibitors, diuretics and digoxin. All patients included in this study were diagnosed with LV dysfunction for at least two years, were using the above-mentioned medications for at least six months, and were symptomatic for at least the previous six months. Patients with organic valvular heart disease, a history of myocardial infarction, ischemic ECG findings, angiographically significant coronary artery disease (more than 50% stenosis in any epicardial coronary artery), atrial fibrillation, chronic liver or kidney failure, as well as patients with permanent pacemakers were excluded from the study. The study protocol was approved by the institutional review board and the subjects gave written informed consent for their participation in the study.

ECG: The resting 12-lead ECG (0.5 to 150 Hz, 25 mm/sec, 10 mm/mV) was analyzed by two independent clinicians who were blinded to echocardiographic data. There was 99.5% concordance for ECG signs. In case of disagreement, the final diagnosis was achieved by mutual agreement. The fragmented QRS (fQRS) included various RSR' patterns and was defined by the presence of an additional R wave (R' prime), notching in nadir of the S wave, notching of R wave, or the presence of more than one R prime (fragmentation) in two contiguous leads corresponding to a major myocardial segment as previouslu described (22) (Figure-1).

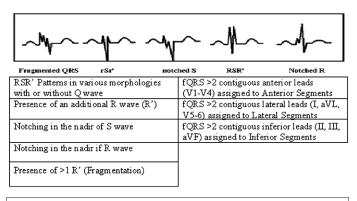

Figure 1: Definition of fragmented QRS complexes and corresponding myocardial segments on surface ECG.

Presence of fQRS in >2 contiguous anterior leads (V1 to V5) were assigned to anterior myocardial segments, in lateral leads (I, aVL, and V5,V6) to the lateral myocardial segments, in inferior leads (II, III, and aVF) to the inferior myocardial segments, and in V1,V2 to the posterior myocardial segments. The fQRS also was seen in more than one myocardial segments in some patients.

Echocardiography: Standard echocardiography with Doppler studies were performed by using a commercially available system (System 5, Vingmed-General Electric, Horten, Norway). Two echocardiographers who are unaware of the study performed the examinations and they were blinded for the ECG's and clinical status of the patients. LV dimension and ejection fraction were measured by two dimensional guided M-mode echocardiography according to the guidelines of the American Society of Echocardiography.(27) The maximal rate of LV systolic pressure increase (LV dP/dt) was used as an index of LV systolic performance and was estimated from the steepest increasing segment of the continuous wave Doppler of the mitral regurgitation velocity spectrum. (28) Tissue Doppler imaging was performed in the apical views (four chamber, two chamber, and long axis) for the long axis motion of the LV. (29) Two-dimensional echocardiography with tissue Doppler color imaging was performed with a 2.5 MHz phase array transducer. The system was set by bypassing the high pass filter, while the low frequency Doppler shifts were input directly into an autocorrelator. Gain settings, filters, and pulse repetitive frequency were adjusted to optimize color saturation, and a color Doppler frame scanning rate of 100-140 Hz was used. At least three consecutive beats were stored and the images were digitised and analysed off-line by a computer (EchoPac 6.3, Vingmed-General Electric). Myocardial regional velocity curves were constructed from the digitised images. For detail assessment of regional myocardial function, 7x7 mm of sampling window was placed at the myocardial segment of interest. In each view, both the basal and mid segments were assessed. In this way septal, anteroseptal, anterior, lateral, inferior, posterior segments at both basal and middle levels and anterolateral and posteromedial papillary muscles were interrogated. For the measurement of timing, the beginning of the QRS complex was used as the reference point, where the time to peak myocardial sustained systolic (TS) was quantified. For

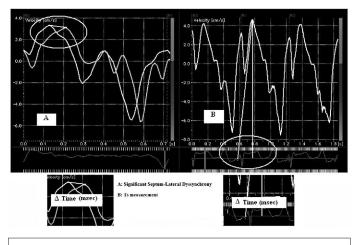

**Figure 2:** Tissue Doppler derived myocardial velocity curves demonstrating significant septum-lateral systolic dyssynchrony and Ts measurement.

each segment and papillary muscle. (30) (Figure 2) The estimated interobserver and intraobserver variabilities were 4.3% and 3.7% respectively. All echocardiographic studies were performed by an experienced echocardiographer who was blinded for the ECG data. For the assessment of synchronicity the maximal difference in Ts between basal and lateral segments (ASE Sep-Lat Sist) and between anterolateral and posteromedial papillary muscles (ASE Inter PAP Sist) were calculated. To assess global cardiac function, the myocardial sustained systolic (S), early diastolic (E) and late diastolic (A) velocities from the basal septal and basal lateral segments were calculated. Significant systolic dyssynchrony was defined as ASE Sep-Lat Sist > 60 msn and ASE Inter PAP Sist > 60 ms. (31,32) FMR was graded according to "proximal isovelocity surface area" (PISA) method. (33) Mitral regurgitant volume (FMR Vol ml) was defined as the variable determining the severity.

Statistical Analysis: Analysis was performed using a statistical software program (SPSS forWindows, version 13.0; SPSS Inc, Chicago, Illinois, USA). Data are presented as mean  $\pm$  SD, controlled for normal distribution by Kolmogorov-Smirnov test, and compared by using paired student t-test. Finally, nonparametric tests, such as Mann-Whitney U test, were used when the distribution was not normal. Categorical data between two or more groups were compared by the Pearson<sup>-</sup> 2 test. Sensitivity was defined by the number of true positives for the presence of fQRS complexes and

Table 1: Demographical, clinical and echocardiographic characteris-	
tics of the study patients	

Gender (F/M)	11/36
Age	38±15
NYHA (I-II / III-IV)	33/14
Left atrium (cm)	4.9±0.8
LVESD (cm)	6.2±0.7
LVEDD (cm)	7.1±0.8
IVS (cm)	1±0.28
PW (cm)	1±0.26
EF (%)	26.6±8
EPSS (cm)	2.4±0.5
dP/dt (mmHg/msn)	511±153
FMR Vol (ml)	24±15
Mitral E Vel (m/sn)	0.9±0.26
Mitral A Vel (m/sn)	0.4±0.17
E/A	2.4±1.1
EDT (msn)	127±64
IVRT (msn)	91±33
PAP (mmHg)	52±14
RV TDI s (cm/sn)	7±2.2
Sep TDI s (cm/sn)	2.9±1.1
Sep TDI e (cm/sn)	3.3±1.9
Sep TDI a (cm/sn)	3.4±1.7

LVESD: Left ventricular end systolic diameter; LVEDD:Left ventricular end diastolic diameter; IVS:Interventricular septum; PW:Posterior wall; EF:Left ventricular ejection fraction; EPSS:End point septal seperation; EDT: E wave deceleration time; IVRT:Isovolumetric relaxation time; PAP: Pulmonary artery systolic pressure. FMR Vol: Functional mitral regurgitant volume a corresponding intraventricular dyssynchrony for suitable myocardial segments. Specificity was defined as the number of true negatives with no fQRS complexes and normally defined synchronicity. A P-value < 0.05 was considered to be significant.

### RESULTS

Study group included 11 females (%23), 36 males (%77). Mean age was  $38\pm15$ . Demographical, clinical, and echocardiographic characteristics of the study population and the differences between two groups are shown in Table-1 and Table-2.

 Table 2: Demographical, clinical and echocardiographic characte 

 ristics of the patients with and without fragmented QRS complexes

	Fragmented QRS (N=31)	Normal QRS (N=16)	Р
Gender (F\M)	6/25	5/11	NS
Age	40±15	35±15	NS
NYHA (I-II / III-IV)	20/11	13/3	NS
Left atrium (cm)	5±0.7	4.8±1	NS
LVEDD (cm)	7.2±0.9	6.8±0.7	NS
LVESD (cm)	6.3±0.7	6±0.7	NS
IVS (cm)	1.1±0.3	1±0.3	NS
PW (cm)	1±0.2	1±0.3	NS
EF (%)	27±8	26±7	NS
EPSS (cm)	2.4±0.5	2.3±0.4	NS
dP/dt (mmHg/msn)	493±159	539±143	NS
FMR Vol (ml)	27.5±16	17±9	0.043
E/A	2.6±0.9	2.4±1.2	NS
EDT (msec)	103±58	140±64	0.01
IVRT (msec)	78±28	98±33	0.044
PAP (mmHg)	48±9	52±17	NS
RV TDI s (cm/sn)	7.2±2.4	6.7±1.8	NS
Sep TDI s (cm/sn)	2.6±1.2	3.3±0.9	0.033
Sep TDI e (cm/sn)	2.9±1.6	3.9±2.3	NS
Sep TDI a (cm/sn)	3.7±1.8	2.7±1.5	NS
Lat TDI s (cm/sn)	2.4±0.7	3.6±1.6	0.007
Lat TDI e (cm/sn)	4.2±2.3	6±3.6	NS
Lat TDI a (cm/sn)	3.2±2	2.6±1.5	NS
ASE Sep-Lat Sys (msn)	72±48	46±24	0.041
ASE Inter Pap Sys (msn)	48±36	26±22	0.033

LVESD: Left ventricular end systolic diameter; LVEDD:Left ventricular end diastolic diameter; IVS:Interventricular septum; PW:Posterior wall; EF:Left ventricular ejection fraction; EPSS:End point septal seperation; EDT: E wave deceleration time; IVRT:Isovolumetric relaxation time; PAP: Pulmonary artery systolic pressure. FMR Vol: Functional mitral regurgitant volume.

Patients were categorized into two subgroups according to having (n=31; 66%) and not having (n=16; 34%) f QRS complexes in their basal ECGs. Patients with fQRS had more ASE Sep-Lat Sist than patients without fQRS (18 vs 4; p=0.031). There was no statistical difference between the prevalence of ASE Inter PAP Sist between the two groups. Patients with fQRS had higher FMR regurgitant volumes (p=0.043), shorter E wave deceleration (p=0.01) and isovolumetric relaxation time (p=0.044), lower basal septal (p=0.033) and basal lateral (p=0.007) TDI peak systolic velocities. Patients with fQRS had higher ASE Sep-Lat Sys (p=0.041) and ASE Inter PAP Sys (p=0.033) values than without fQRS. The remaining parameters between the two groups were similar.

## DISCUSSION

Our study revealed that presence of fQRS complexes in ECG is associated with intraventricular and papillary muscle dysynchrony in patients with narrow QRS intervals and sinus rhythm. This group of patients were also having higher FMR than the patients without fQRS complexes. Although it did not reach statistical siginficance, patients with fQRS complexes were having higher NYHA class, larger left atrial diameter, and lower dP/dt values suggesting this finding may be associated with the severity of heart failure. Tissue Doppler derived peak systolic velocities obtained from the septum and lateral wall were significantly lower in these patients supporting this hypothesis.

FMR is a common finding in congestive heart failure. It has been associated with worse prognosis, therefore its treatment is one of the goals of the medical and surgical management options of heart failure. (34,35) Surgical treatment of FMR aims to decrease the mitral annular diameter, however mitral regurgitation persists or recurs in many cases. (36,37) On the other hand, CRT improves FMR in the early and late setting. (9-11, 15-16, 38) This is most likely secondary to the improved coordination of papillary muscular contractions following the CRT. (10,15,16) However, FMR does not improve in all the patients following CRT. One possible explanation for this finding is papillary muscle dyssynchrony. (16) Recently, intraventricular dyssynchrony has been reported in patients with narrow QRS intervals and these patients may benefit from CRT. (17,18,23,31,39) Soyama and coworkers reported that the dyssynchronous activation of myocardial segments adjacent to papillary muscles resulted mitral regurgitation in DCM patients with narrow QRS intervals. (12) Therefore, simple indicators in determining the presence of intraventricular and papillary muscle dyssynchrony may be useful for the clinicians in DCM patients with narrow QRS intervals. The presence of fragmented QRS in 12-lead ECG is associated with increased adverse cardiac events and mortality in patients with coronary artery disease. (23) Das, et al. reported that the presence of fragmented QRSs has a better sensitivity and negative predictive value than Q waves in ECG for detection of myocardial scar in patients with narrow QRS complexes. (22) Myocardial scar and/or ischemia cause nonhomogenous ventricular activation which results in fragmentation in ECG (40,41). Dyssynchronic contraction pattern might be secondary to nonhomogenous intraventricular activation and uncoordinated depolarization of viable myocyte groups which are surrounded by fibrotic tissue (23). Presence of intraventricular and papillary muscle dyssynchrony in patients with fQRS complexes in our study is also a finding suggesting this hypothesis.

Surgical treatment of mitral regurgitation is associated with significant morbidity and mortality. Therefore, alternative treatment options such as CRT is crucial in the management of heart failure. (42) Achilli and coworkers demonstrated the reduction of FMR by CRT in 14 patients with intraventricular dyssynchrony and narrow QRS intervals. (39) We suggest that presence of fQRS may be useful in detection of intraventricular and papillary dyssynchrony as well as estimate which patients have significant FMR in the non-ischemic DCM population. Hence, this finding can be helpful in patient selection for CRT.

## REFERENCES

**1.** ACC/AHA 2005 Guideline Update for the Diagnosis and Management of Chronic Heart Failure in the Adult: a report of the American College of Cardiology/American Heart Association Task Force on Practice Guidelines (Writing Committee to Update the 2001 Guidelines for the Evaluation and Management of Heart Failure): developed in collaboration with the American College of Chest Physicians and the International Society for Heart and Lung Transplantation: endorsed by the Heart Rhythm Society. Circulation. 2005;112:e154-235.

**2.** Pitt B, Zannad F, Remme WJ, Cody R, Castaigne A, Perez A Palensky J, Wittes J. The effect of spironolactone on morbidity and mortality in patients with severe heart failure. N Engl J Med 1999;341:709–17.

**3.** Zannad F, Briancon S, Juilliere Y, Mertes PM, Villemot JP, Alla F, Virion JM. Incidence, clinical and etiologic features, and outcomes of advanced chronic heart failure: the EPICAL study. J Am Coll Cardiol 1999;33:734–42.

**4.** Blondheim DS, Jacobs LE, Kotler MN, Costacurta GA, Parry WR. Dilated cardiomyopathy with mitral regurgitation: decreased survival despite a low frequency of left ventricular thrombus. Am Heart J 1991;122:763–71.

**5.** Junker A, Thayssen P, Nielsen B, Andersen PE. The hemodynamic and prognostic significance of echo-Dopplerproven mitral regurgitation in patients with dilated cardiomyopathy. Cardiology 1993;83:14–20.

**6.** Kaul S, Spotnitz WD, Glasheen WP, Touchstone DA. Mechanism of ischemic mitral regurgitation: an experimental evaluation. Circulation 1992;84:2167-80.

**7.** D'Cruz IA, Shroff SG, Janicki JS, Jain A, Reddy HK, Lakier JB. Differences in the shape of the normal, cardiomyopathic and volume overloaded human left ventricle. J Am Soc Echocardiogr 1989;2:358-67.

**8.** Tibayan FA, Rodriguez F, Zasio MK, Bailey L, Liang D, Daughters GT, Langer F, Ingels NB Jr, Miller DC. Geometric distortions of the mitral valvular-ventricular complex in chronic ischemic mitral regurgitation. Circulation 2003;108:116-21.

**9.** Breidhart OA, Sinha AM, Schwammenthal E, Bidaoui N, Markus KU, Franke A, Stellbrink C. Acute effects of cardiac resynchronization therapy on functional mitral regurgitation in advanced systolic heart failure. J Am Coll Cardiol 2003;41:765-70. **10.** Cleland JG, Daubert JC, Erdmann E, Freemantle N, Gras D, Kappenberger L, Tavazzi L; Cardiac Resynchronization-Heart Failure (CARE-HF) Study Investigators.: the effect of cardiac resynchronization on morbidity and mortality in heart failure. N Engl J Med 2005;352:1539-49.

**11.** Kanzaki H, Bazaz R, Schwartzman D, Dohi K, Sade LF, Gorcsan J. A mechanism for immediate reduction in mitral regurgitation after cardiac resynchronization therapy: insights from mechanical activation strain mapping. J Am Coll Cardiol 2004;44:1619-25.

**12.** Soyama A, Kono T, Mishima T, Morita H, Ito T, Suwa M, Kitaura Y. Intraventricular dyssynchrony may play a role in the development of mitral regurgitation in dilated cardiomyopathy. J Card Fail 2005;11:631-7.

**13.** Bristow MR, Saxon LA, Boehmer J, Krueger S, Kass DA, De Marco T, Carson P, DiCarlo L, DeMets D, White BG, DeVries DW, Feldman AM. Comparison of medical therapy, pacing and defibrillation in heart failure (COMPANION) investigators: cardiac-resynchronization therapy with or without an implantable defibrillator in advanced chronic heart failure. N Engl J Med 2004;350:2140-50.

**14.** Linde C, Leclercq C, Rex S, Garrigue S, Lavergne T, Cazeau S, McKenna W, Fitzgerald M, Deharo JC, Alonso C, Walker S, Braunschweig F, Bailleul C, Daubert JC. Long-term benefits of biventricular pacing in congestive heart failure: results from the multisite stimulation in cardiomyopathy (MUS-TIC) study. J Am Coll Cardiol 2002;40:111-8.

**15.** Karvounis HI, Dalamaga EG, Papadopoulos CE, Karamitsos TD, Vassilikos V, Paraskevaidis S, Styliadis IH, Parharidis GE, Louridas GE. Improved Papillary Muscle Function Attenuates Functional Mitral Regurgitation in Patients with Dilated Cardiomyopathy After Cardiac Resynchronization Therapy. J Am Soc Echocardiogr 2006;19:1150-1157.

**16.** Ypenburg C, Lancellotti P, Tops LF, Bleeker GB, Holman ER, Piérard LA, Schalij MJ, Bax JJ. Acute Effects of Initiation and Withdrawal of Cardiac Resynchronization Therapy on Papillary Muscle Dyssynchrony and Mitral Regurgitation. J Am Coll Cardiol 2007;50:2071–7

**17.** Yu CM, Lin H, Zhang Q, Sanderson JE. High prevalence of left ventricular systolic and diastolic asynchrony in patients with congestive heart failure and normal QRS duration. Heart 2003;89:54–60.

**18.** Bleeker G, Schalij M, Molhoek S, Holman E, Verwey H, Steendijk P, van der Wall EE, Bax JJ. Frequency of Left Ventricular Dyssynchrony in Patients With Heart Failure and a Narrow QRS Complex. Am J Cardiol 2005;95:140–142.

**19.** Auricchio A, Yu CM. Beyond the measurement of QRS complex toward mechanical dyssynchrony: cardiac resynchronisation therapy in heart failure patients with a normal QRS duration. Heart 2004;90:479–481.

**20.** Ghio S, Constantin C, Klersy C, Serio A, Fontana A, Campana C, Tavazzi L. Interventricular and intraventricular dyssynchrony are common in heart failure patients, regardless of QRS duration. Eur Heart J. 2004;25:571-8.

**21.** Dohi K, Suffoletto M, Murali S, Bazaz R, Gorcsan J. Benefit of cardiac resynchronization therapy to a patient with a narrow QRS complex and ventricular dyssynchrony identified by tissue synchronization imaging. Eur J Echocardiogr. 2005;6:455-60 **22.** Das M, Khan B, Jacob S, Kumar A, Mahenthiran J. Significance of a Fragmented QRS Complex Versus a Q Wave in Patients With Coronary Artery Disease. Circulation. 2006;113:2495-2501.

**23.** Das M, Saha C, El Masry H, Peng J, Dandamudi G, Mahenthiran J, McHenry P, Zipes DP. Fragmented QRS on a 12-lead ECG: A predictor of mortality and cardiac events in patients with coronary artery disease. Heart Rhythm 2007;4:1385–1392.

**24.** Pietrasik G, Goldenberg I, Zdzienicka J, Moss A, Zareba W. Prognostic Significance of Fragmented QRS Complex for Predicting the Risk of Recurrent Cardiac Events in Patients With Q-Wave Myocardial Infarction. Am J Cardiol 2007;100:583–586.

**25.** El-Sherif N. The rsR' pattern in left surface leads in ventricular aneurysm. Br Heart J 1970;32:440-8.

**26.** Reddy CV, Cheriparambill K, Saul B, Makan M, Kassotis J, Kumar A, Das MK. Fragmented left sided QRS in absence of bundle branch block: sign of left ventricular aneurysm. Ann Noninvasive Electrocardiol 2006;11:132-8.

**27.** Sahn DJ, DeMaria A, Kisslo J, Weyman A. Recommendations regarding quantitation in M-mode echocardiography: results of a survey of echocardiographic measurements. Circulation 1978;58:1072–83.

**28.** Bargiggia GS, Bertucci C, Recusani F, Raisaro A, de Servi S, Valdes-Cruz LM, Sahn DJ, Tronconi L. A new method for estimating left ventricular dP/dt by continuous wave Doppler-echocardiography: validation studies at cardiac catheterization. Circulation 1989;80:1287-92.

**29.** Yu CM, Wang Q, Lau CP, Tse HF, Leung SK, Lee KL, Tsang V, Ayers G. Reversible impairment of left and right ventricular systolic and diastolic function during short-lasting atrial fibrillation in patients with an implantable atrial defibrillator: a tissue Doppler imaging study. Pacing Clin Electrophysiol 2001;24:979–88.

**30.** Yu CM, Chau E, Sanderson JE, Fan K, Tang MO, Fung WH, Lin H, Kong SL, Lam YM, Hill MR, Lau CP. Tissue Doppler echocardiographic evidence of reverse remodeling and improved synchronicity by simultaneously delaying regional contraction after biventricular pacing therapy in heart failure. Circulation 2002;105:438–45.

**31.** Bleeker GB, Schalij MJ, Molhoek SG, Verwey HF, Holman ER, Boersma E, Steendijk P, Van Der Wall EE, Bax JJ. Relationship between QRS duration and left ventricular dyssynchrony in patients with end-stage heart failure. J Cardiovasc Electrophysiol 2004;15:544 –549.

**32.** Bax JJ, Marwick TH, Molhoek SG, Bleeker GB, van Erven L, Boersma E, Steendijk P, van der Wall EE, Schalij MJ. Left ventricular dyssynchrony predicts benefit of cardiac resynchronization therapy in patients with end-stage heart failure before pacemaker implantation. Am J Cardiol. 2003 15;92(10):1238-40.

**33.** Enriquez-Sarano M, Miller FA, Hayes SN, Bailey KR, Seward JB. Effective mitral regurgitant orifice area: clinical use and pitfalls of the proximal isovelocity surface area method. J Am Coll Cardiol 1995;25:703-9.

**34.** Grigioni F, Enriquez-Sarano M, Zehr KJ, Bailey KR, Tajik AJ. Ischemic mitral regurgitation: long term outcome and prognostic implications with quantitative Doppler assessment. Circulation 2001;103:1759-64.

**35.** Hausmann H, Siniawski H, Hetzer R. Mitral valve reconstruction and replacement for ischemic mitral insufficiency: seven years follow up. J Heart Valve Dis 1999;8:536-42.

**36.** Tibayan FA, Rodriguez F, Langer F, Zasio MK, Bailey L, Liang D, Daughters GT, Ingels NB Jr, Miller DC. Annular remodeling in chronic ischemic mitral regurgitation: ring selection implications. Ann Thorac Surg 2003;76:1549–54.

**37.** Rankin JS, Feneley MP, Hickey MS, Muhlbaier LH, Wechsler AS, Floyd RD, Reves JG, Skelton TN, Califf RM, Lowe JE. A clinical comparison of mitral valve repair versus valve replacement in ischemic mitral regurgitation. J Thorac Cardiovasc Surg 1988;95:165–177.

**38.** Brandt RR, Reiner C, Arnold R, Sperzel J, Pitschner HF, Hamm CW. Contractile response and mitral regurgitation after temporary interruption of long-term cardiac resynchronization therapy. Eur Heart J 2006;27:187-92.

**39.** Achilli A, Sassara M, Ficili S, Pontillo D, Achilli P, Alessi C, De Spirito S, Guerra R, Patruno N, Serra F. Long-term effectiveness of cardiac resynchronization therapy in patients with refractory heart failure and "narrow" QRS. J Am Coll Cardiol 2003;42:2117–24.

**40.** Flowers NC, Horan LG, Thomas JR, Tolleson WJ. The anatomic basis for high-frequency components in the electrocardiogram. Circulation 1969;39:531–539.

**41.** Gardner PI, Ursell PC, Fenoglio JJ Jr, Wit AL. Electrophysiologic and anatomic basis for fractionated electrograms recorded from healed myocardial infarcts. Circulation 1985;72:596–611.

**42.** Bolling SF, Pagani FD, Deeb GM, Bach DS. Intermediateterm outcome of mitral reconstruction in cardiomyopathy. J Thorac Cardiovasc Surg 1998;115:381–6.