Pseudo-Ventricular Tachycardia Pattern due to **Electromagnetic Interference**

Elektromanyetik Etkileşime Bağlı Yalancı Ventriküler Taşikardi Paterni

Osman Turak¹, Uğur Canpolat², Serkan Topaloğlu¹

- ¹ Türkiye High Specialization Training and Research Hospital, Clinic of Cardiology, Ankara, Turkey
- ² Hacettepe University Faculty of Medicine, Department of Cardiology, Ankara, Turkey

A 26-year-old male presented with palpitation. Electrocardiogram (ECG) revealed normal sinus rhythm. Echocardiography results were normal. Holter monitoring revealed wide QRS complex tachycardia, likely VT (Figure 1). Therefore, the patient was referred to our hospital for an electrophysiological study. However, a closer observation of the tracings revealed the continued presence of normal ORS complexes in the baseline rhythm cycle length within the apparent wide complexes and an unstable baseline on the ECG before the tachycardia events. This resulted in the recognition that the wide complexes were ECG artifacts. Also the patient confirmed that he had been working in the base station during abnormal records. The most likely cause of the ECG artifact was the influence of electromagnetic interference on holter monitoring in the base station^[1]. An ECG artifact can closely simulate VT, and physicians should include it in their differential diagnosis of wide complex tachycardias to minimize unneeded procedures^[2].

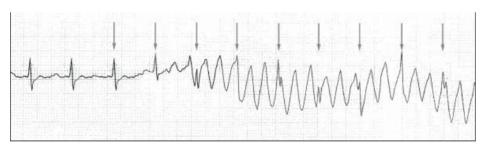

Figure 1. Electrocardiographic strip (lead II) showing polymorphic wide QRS complex tachycardia run. Red arrows signing

REFERENCES

- Marquez F, Colin L, Guevara M, Iturralde P, Hermesillo AG. Common electrocardiographic artifacts mimicking arrhythmias in ambulatory monitoring. Am Heart J 2002;144:187-97.
- Knight BP, Pelosi F, Michaud GF, Strickberger SA, Morady F. Clinical consequences of electrocardiographic artifact mimicking ventricular tachycardia. N Engl J Med 1999;341:1270-74.

Correspondence

Uğur Canpolat

E-mail: dru_canpolat@yahoo.com Submitted: 31.10.2015 Accepted: 04.01.2016

@ Copyright 2016 by Koşuyolu Heart Journal. www.kosuvoluheartiournal.com

