Aortic Dissection Occurring in a Patient with Bicuspid Aortic Valve and a Specific Autoimmune Disease: A Case Report

Muhammet Bozgüney¹, Burak Açıkgöz², Hüseyin Ede³, Yunus Keser Yılmaz², Çiğdem Ünal Kantekin⁴

- ¹ Kayseri Training and Research Hospital, Clinic of Cardiovascular Surgery, Kayseri, Turkey
- ² Bozok Univesity Faculty of Medicine, Department of Cardiovascular Surgery, Yozgat, Turkey
- ³ Bozok University Faculty of Medicine, Department of Cardiology, Yozgat, Turkey
- ⁴ Bozok Univesity Faculty of Medicine, Department of Anesthesiology, Yozgat, Turkey

ABSTRACT

Cardiovascular events can be observed in the patients with specific autoimmune diseases. Ankylosing spondylitis is a chronic, inflammatory, autoimmune disease with articular and extra-articular clinical manifestations, including rare cardiovascular occasions. Ascending aortic dissection is a life-threatening disease which requires immediate diagnosis and intervention. Aortic dissection has typical symptoms, such as sudden onset of back pain, chest pain, and syncope as well as atypical symptoms which can delay the diagnosis related to the increased mortality. We aimed to present the case of a patient who had aortic dissection extending to the right coronary artery and ankylosing spondylitis with atypical symptoms.

Key Words: Spondylitis; ankylosing; aortic valve insufficiency; aortic dissection

Biküspit Aortalı ve Spesifik Otoimmün Hastalıklı Bir Hastada Gelişen Aort Diseksiyonu: Bir Olgu Sunumu

ÖZET

Spesifik otoimmün hastalığı olan hastalarda kardiyovasküler hadiseler gözlenebilir. Ankilozan spondilit, nadir şekilde kardiyovasküler durumları da içeren ekstraartiküler ve artiküler klinik bulgularla seyreden kronik, inflamatuvar, otoimmün bir hastalıktır. Acil tanı ve girişim yapılmasını gerektiren asenden aort diseksiyonu yaşamı tehdit eden bir patolojidir. Aort diseksiyonu, ani ortaya çıkan sırt ağrısı, göğüs ağrısı ve senkop gibi tipik belirtilere sahip olabileceği gibi tanıyı geciktirerek artmış mortalite ile ilişkili olabilen atipik semptomlara da sahip olabilir. Sağ koroner artere uzanan aort disekiyonu olan, atipik semptomlu bir ankilozan spondilit olgusunu sunmayı amaçladık.

Anahtar Kelimeler: Spondilit; ankilozan; aort kapağı yetmezliği; aort diseksiyonu

INTRODUCTION

Ankylosing spondylitis is a chronic, inflammatory, and rheumatic disease consisting of a hereditary pattern with many different articular and extra-articular clinical manifestations. Cardiovascular events including aortic valve and the aortic wall disease can be observed in specific autoimmune diseases such as ankylosing spondylitis⁽¹⁾. Bicuspid aortic valve is seen in 1%-2% of the general population. It can be complicated with the pathologies involving aortic wall in the form of dilation, aneurysm, and dissection⁽²⁾. Patients with aortic dissection are usually admitted to the hospital with typical symptoms such as sudden onset of back pain, chest pain, and syncope or rarely with atypical symptoms such as vomiting and dyspnea. These atypical symptoms can delay the diagnosis leading to increased mortality rate.

Here, we aimed to present the case of a patient who had aortic dissection, bicuspid aortic valve, and ankylosing spondylitis with atypical symptoms.

CASE REPORT

A 41-year-old female patient with previously diagnosed HLA-B27 negative ankylosing spondylitis and emphysematous lung disease was admitted to the emergency room with vomiting, left hemiparesis and loss of consciousness. Chest X-Ray and electrocardiogram (ECG) were observed to be normal. Cranial computerized tomography (CT) showed no



Correspondence

Burak Açıkgöz

E-mail: medrat80@gmail.com Submitted: 15.05.2015 Accepted: 05.07.2015

© Copyright 2017 by Koşuyolu Heart Journal. Available on-line at www.kosuyoluheartjournal.com

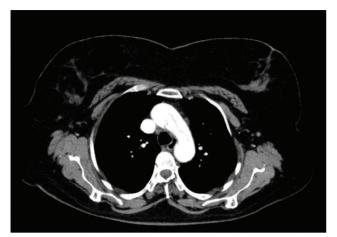

Figure 1. Computed tomography angiography (CTA) image of dissection in arcus aorta.

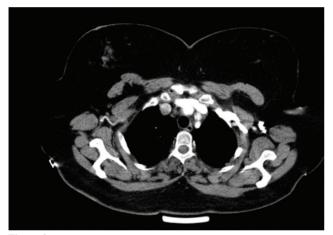

Figure 2. The computed tomography angiography (CTA) image of extension of the aortic dissection at the level of carotid arteries.

abnormality. CT angiography of chest and abdomen revealed De Bakey Type I aortic dissection extending to the right coronary artery, bilateral main carotid arteries cranially, and bilateral main iliac arteries caudally (Figures 1,2). Ascending aorta was 39 mm in diameter. Celiac artery, superior mesenteric artery, and left renal artery arose from true lumen while right renal artery arose from false lumen. Both lungs had centriacinar emphysematous changes. Mild aortic insufficiency, trivial mitral regurgitation, and left ventricular ejection fraction (LVEF) of 60% were detected in transthoracic echocardiography (TTE). Emergent surgery was planned. Median sternotomy was applied following polytetrafluoroethylene (PTFE) graft anastomosis to the right subclavian artery as arterial access for cardiopulmonary bypass (CPB). CPB was constituted after two-stage venous cannulation via right atrium and mild hypothermia was issued. Bicuspid aortic valve which could not be preoperatively excluded in TTE because of suboptimal imaging quality was observed during intraoperative exploration with mild aortic insufficiency. Therefore, modified Bentall procedure and coronary artery

bypass grafting to the right coronary artery using saphenous vein as graft was performed. The patient was followed without any complication postoperatively and discharged from hospital on the 15th day of the surgery.

Methods

Literature search was performed via MEDLINE with the combinations of medical subject headings (MeSH) terms "spondylitis," "ankylosing," "aortic dissection," and "aortic valve insufficiency." The relevant articles were gathered and the references of those articles were assessed for any further relevant information.

Review of Literature

Three cases of aortic dissection with ankylosing spondylitis have been previously reported.

The first case was reported by Takagi et al. in 2004⁽³⁾. They presented a 65-year-old man with severe chest and back pain. He had no findings of Marfan's syndrome on physical examination but he had HLA-B27 negative ankylosing spondylitis. CT scan revealed Stanford Type A aortic dissection. The ascending aorta and the total arch replacement were performed successfully with selective cerebral perfusion. He was discharged without any problem and on follow-up. The authors emphasized that this was the first case in the literature with aortic dissection and ankylosing spondylitis coexistence.

Takagi et al. reported a 68-year-old female case of ascending aortic dissection with ankylosing spondylitis in 2005⁽⁴⁾. The patient presented no traits of Marfan's syndrome on physical examination. Urgent replacement of ascending aorta was performed. She had hypocystinemia and had a past history of HLA-B27 negative ankylosing spondylitis without any medication. In this case, the authors discussed the relationship between hypocystinemia and fibrillin-1 accumulation thus susceptibility to the aortic dissection.

The last case which was reported for coexistence of ankylosing spondylitis and aortic dissection was published by Juan et al. in 2008⁽⁵⁾. They presented a 38-year-old male patient with HLA-B27 positive ankylosing spondylitis and aortic dissection. The patient had no phenotype of Marfan's syndrome on physical examination. They performed Bentall procedure.

DISCUSSION

Patients with autoimmune diseases such as ankylosing spondylitis can have serious life-threatening cardiovascular problems without presence of symptoms. They usually present aortic root and valve problems with conduction defects⁽¹⁾. In our case, the patient had bicuspid aortic valve and aortic dissection involving coronary artery and bilateral carotid artery.

Bicuspid aortic valve is a risk factor for progressive aortic dilation, aneurysm formation and dissection. In our case, both ankylosing spondylitis and bicuspid aortic valve can be assessed as risk factors for aortic dissection. Although there have been several studies reporting ascending, descending and abdominal aortic aneurysms with ankylosing spondylitis, only 3 cases of ascending aortic dissection with ankylosing spondylitis have been reported in the literature⁽³⁻⁵⁾. To the best of our knowledge, this is the fourth case of ankylosing spondylitis with ascending aortic dissection (De Bakey Type I) extending to bilateral carotid system and right coronary artery.

Atypical symptoms such as vomiting or dyspnea can be observed during acute aortic dissections. Our patient had vomiting as nonspecific sign. Those are the signs and symptoms which make differential diagnosis of aortic dissection difficult.

In conclusion, the patients who admit to the emergency room with atypical symptoms for aortic dissection such as vomiting or dyspnea should be evaluated carefully in multidisciplinary fashion not to neglect the diagnosis of aortic dissection. In addition, patients suffering from certain autoimmune diseases should be followed regularly for possible cardiovascular pathologies.

REFERENCES

- Palazzi C, D Angelo S, Lubrano E, Olivieri I. Aortic involvement in ankylosing spondylitis. Clin Exp Rheumatol 2008;26(3 Suppl 49):S131-4.
- Friedman T, Mani A, Elefteriades JA. Bicuspid aortic valve: clinical approach and scientific review of a common clinical entity. Expert Rev Cardiovasc Ther 2008;6:235-48.
- Takagi H, Kato T, Matsuno Y, Umeda Y, Fukumoto Y, Mori Y, et al. Aortic dissection without Marfan's syndrome in ankylosing spondylitis. J Thorac Cardiovasc Surg 2004;127:600-2.
- Takagi H, Sekino S, Umemoto T. Aortic dissection and ankylosing spondylitis in hypocystinemia. J Thorac Cardiovasc Surg 2005;129:1198.
- Juan A, Ibanez M, Saez de Ibarra JI, Ros I, Cremer D, Rosell J. Dissection of the ascending aorta in a patient with HLA-B27 associated ankylosing spondylitis. J Rheumatol 2008;35:713-6.